dmj

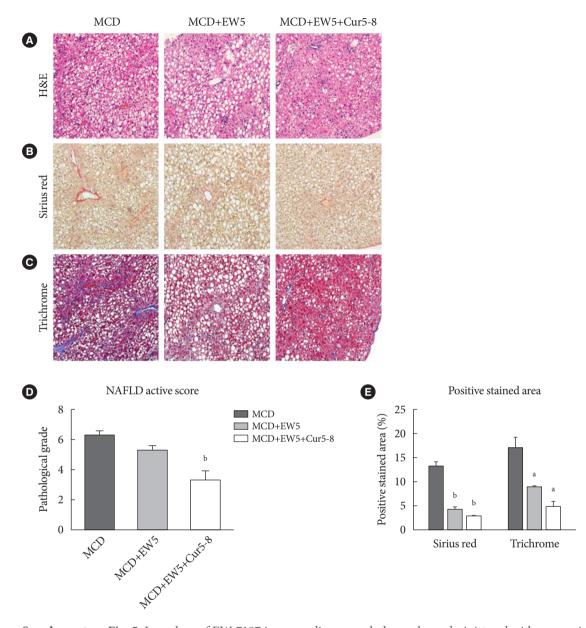

Supplementary Fig. 5. Low-dose of EW-7197 improves liver morphology when administered with curcumin 2005-8 (Cur5-8). (A, D) The degree of lipid droplet accumulation was confirmed through H&E staining and nonalcoholic fatty liver disease (NAFLD) active score was scored. (B, C, E) Hepatic fibrosis was verified by Sirius red and trichrome staining and positive stained area was measured. ^aP<0.05 vs. methionine-choline-deficient diet (MCD), ^bP<0.001 vs. MCD.